CASEREPORT (CCBY-SA)



UDC: 616.34-022-079.4 DOI: https://doi.org/10.2298/VSP200731020M

Unusual manifestation of gastric mucormycosis in a patient with rheumatoid arthritis

Neobična manifestacija gastričnog tipa mukormikoze kod bolesnice sa reumatoidnim artritisom

Marija Milić Perović*, Nenad Šolajić[†], Lidija Vučković Hardi[‡], Tamara Knežević Ivanovski[§], Jovan Juloski[¶]

University Medical Center Zvezdara, *Department of Pathology, *Department of Gastroenterology, 'Surgery Clinic "Nikola Spasić", Belgrade, Serbia; †University of Novi Sad, Faculty of Medicine, Department of Pathology, Novi Sad, Serbia; †General Hospital Subotica, Department of Pathology, Subotica, Serbia; *University of Belgrade, Faculty of Medicine, Department of Surgery, Belgrade, Serbia

Abstract

Introduction. Mucormycosis is a life-threatening opportunistic infection whose incidence has significantly risen during the last two decades. The gastrointestinal form is very rare, with the stomach as the most common site of infection, followed by the colon and ileum. Risk factors include uncontrolled diabetes mellitus, corticosteroid use, and organ transplantation. We report a patient with a history of rheumatoid arthritis who has developed gastrointestinal mucormycosis. To the best of our knowledge, this is the first such case reported in the literature. Case report. A 53-year-old female patient with a prior medical history of rheumatoid arthritis was admitted to the hospital due to persisting diarrhea. Physical examination revealed diffuse abdominal tenderness to palpation without meteorism and peritoneal signs. Laboratory results demonstrated systemic inflammation, so antibiotic therapy was administered. Abdominal computed tomography findings revealed inflammation of the rectum and the left co-

Apstrakt

Uvod. Mukormikoza je oportunistička infekcija koja ugrožava život, čija je incidenca u značajnom porastu u poslednje dve decenije. Gastrointestinalni tip ove infekcije se javlja veoma retko, i u njemu je želudac najčešće mesto infekcije, a slede ga kolon i ileum. Faktori rizika su nekontrolisani dijabetes melitus, upotreba kortikosteroida i transplantacija organa. Prikazujemo bolesnicu sa istorijom reumatoidnog artritisa koja je dobila gastrointestinalnu formu mukormikoze. Prema našim podacima, ovo je prvi takav slučaj opisan u literaturi. **Prikaz bolesnika**. Bolesnica sa reumatoidnim artritisom, stara 53 godine, primljena je u bolnicu zbog perzistentne dijareje. Fizičkim pregledom ustanovljena je difuzna osetljivost

lon. Colonoscopy findings were indicative of Crohn's disease. Additionally, the patient had developed profuse rectal bleeding and consequently underwent emergency surgery. Subtotal colectomy with ileostomy and partial gastrectomy was performed. The patient's condition rapidly worsened after the operation, and she died due to multiorgan failure. Histologic findings of resection specimens discovered chronic active colitis and extensive gastric necrosis associated with dense mixed inflammatory infiltration and numerous non-septate and 90-degree branching hyphae. Diagnosis of invasive gastric mucormycosis was obtained, but unfortunately, several days after the patient's death. **Conclusion.** It is very important to obtain high awareness among clinicians of this deadly infection to achieve a prompt diagnosis and effective therapy.

Key words:

arthritis, rheumatoid; diagnosis; diagnosis, differential; digestive system; histological techniques; mucormycosis.

stomaka na palpaciju, bez znakova meteorizma i peritonitisa. Labaratorijski nalazi su ukazali na sistemsku inflamaciju, tako uključena antibiotska terapija. Snimanjem kompjuterizovanom tomografijom nađeni su znaci inflamacije rektuma i levog kolona. Kolonoskopija je ukazivala na Kronovu bolest. Pored toga, bolesnica je razvila profuzno krvarenje iz rektuma i ubrzo je podvrgnuta hitnoj hirurškoj intervenciji. Izvršena je subtotalna kolektomija sa ileostomom i parcijalna gastrektomija. Nakon operacije, stanje bolesnice se naglo pogoršalo i umrla je od multiorganske disfunkcije. Patohistološkom analizom hirurškog materijala otkriven je hronični aktivni kolitis i opsežna nekroza želuca sa infiltracijom gustim mešovitim inflamatornim infiltratom i brojnim hifama, neseptiranim i razgranatim pod pravim uglom. Ustanovljena je mukormikoza, ali, na žalost, tek nekoliko dana nakon smrti bolesnice. **Zaključak.** Veoma je značajno skrenuti pažnju na ovu smrtonosnu infekciju, kako bi se postigla brza dijagnoza i uspešna terapija.

Ključne reči: artritis, reumatoidni; dijagnoza; dijagnoza, diferencijalna; digestivni sistem; histološke tehnike; mukormikoza.

Introduction

Mucormycosis is a life-threatening opportunistic infection whose incidence has significantly risen during the last two decades 1-3. Usually, it is caused by Rhizopus oryzae from the order Mucorales, which belongs to the Mucormycetes class ⁴. Mucorales fungi are thermotolerant molds that are ubiquitous and widely found in forms of infective spores in organic substrates, such as bread, fruits, fermented milk, vegetable matter, alcoholic drinks, soil, and animal excreta 5, 6. The infection is acquired by inhalation, ingestion, or inoculation of spores onto disrupted skin and mucosa. Spores invade previously damaged epithelium and penetrate through endothelial cells, causing thrombosis and massive tissue necrosis ⁷. Therefore, invasive mucormycosis is classified as rhinocerebral syndrome, pulmonary, cutaneous, gastrointestinal, disseminated, and uncommon presentations 5.

The gastrointestinal form is very rare, with the stomach as the most common site of infection, followed by the colon and ileum ⁸. Risk factors include uncontrolled diabetes mellitus, defects in phagocyte function, corticosteroid use, organ or stem cell transplantation, administration of deferoxamine in patients receiving hemodialysis, and iron overload ^{4, 9}. Trauma, burns, and surgery can be predisposing factors in immunocompetent hosts, as well ¹⁰.

We report a patient with a history of rheumatoid arthritis who has developed gastrointestinal mucormycosis. To the best of our knowledge, this is the first such case reported in the literature.

Case report

A 53-year-old female patient with a prior medical history of rheumatoid arthritis was admitted to the hospital due to persisting diarrhea presenting as 5 to 6 watery stools per day, which had lasted for 7 days, accompanied by dysuria. Her previous medical therapy included 20 mg prednisone per day and 10 mg methotrexate per week. The patient appeared pale, dehydrated, and lethargic. She did not have a fever. Her blood pressure was 95/50 mmHg with a heart rate of 95 beats per minute. Physical examination revealed diffuse abdominal tenderness to palpation without meteorism and peritoneal signs. The following laboratory results demonstrated systemic inflammation, leukopenia, hypoglycemia, hypoalbuminemia, and kidney dysfunction: C-reactive protein 229.6 mg/L (normal range 0-5 mg/L); procalcitonin 43.09 ng/L (normal < 0.05 ng/mL); white blood cells count $1.03 \times 10^9/\text{L}$ (normal range $3.40-9.70 \times 10^9/L$); glucose 3.1 mmol/L(normal range 3.9-6.1 mmol/L); albumin 21 g/L (normal range 35-52 g/L); urea 13.9 mmol/L (normal range 2.5-6.7 mmol/L); creatinine 260 µmol/L (normal range 58-96 µmol/L); total protein 42 g/L (normal range 64-83 g/L). Other laboratory test results were unremarkable. Soon afterward, there was an overall impairment of general physical condition. The patient became hemodynamically unstable and developed acute respiratory failure, so she was intubated and put on mechanical ventilation along with inotropic support. Antibiotic therapy, including ciprofloxacin, metronidazole, then meropenem, vancomycin, and colistin, was administered intravenously (iv). Due to leukopenia, thrombocytopenia, and anemia [white blood cell count 1.9×10^9 /L; platelets $16 \times 10^9/L$ (normal range $150-400 \times 10^9/L$); hemoglobin 74 g/L (normal range 120-160 g/L)], filgrastim, units of platelet concentrate and units of reticulocyte were given. Blood culture was positive for Pseudomonas aeruginosa. Chest radiography findings indicated progression to respiradistress syndrome and, therefore, intravenous methylprednisolone was initiated. Significant improvement in the patient's overall condition resulted in the withdrawal of the mechanical ventilation on day 14. During further examination, abdominal computed tomography findings revealed presacral abscess, inflammation of the rectum and the left colon, and free intraperitoneal fluid. Hence, colonoscopy was indicated, and it discovered multiple small ulcers in the rectum, edematous, erythematous mucosa in the colon, with multiple, partially fused erosions, serpiginous ulcers, and individual pseudopolyps. Mucosa had a cobblestone appearance, and the ileocecal valve was distorted. Therefore, these endoscopic findings were indicative of Crohn's disease. Several biopsies were taken, and pathohistological features correlated with acute colitis and were not conclusive for Crohn's disease. Stool samples were negative for Salmonella spp, Shigella spp, Campylobacter spp, Yersinia enterocolitica, and Clostridium difficile toxin. Urine culture showed 100,000,000 colony forming units (CFU) per mL of urine and positivity for Pseudomonas spp. Antibiotic, corticosteroid, and supportive therapy was continued. Nevertheless, there was an exacerbation of the patient's condition with loss of consciousness, seizures, and respiratory failure, so mechanical ventilation was initiated again. Additionally, the patient had developed profuse rectal bleeding and consequently underwent emergency surgery. Intraoperative findings revealed necrosis of the transverse colon and posterior wall of the stomach with clear ascitic fluid. For that reason, subtotal colectomy with ileostomy and partial gastrectomy was performed. However, even with the aggressive surgical and medical approach, the patient's condition rapidly worsened after the operation, and she passed away due to multi-organ failure on the 57th day of hospitalization. Histologic findings

of resection specimens discovered chronic active colitis and extensive gastric necrosis associated with dense mixed inflammatory infiltration and numerous non-septate and 90-degree branching *hyphae* (Figures 1–4). Diagnosis of invasive gastric mucormycosis was obtained, but unfortunately, several days after the patient's death. An autopsy was not performed.

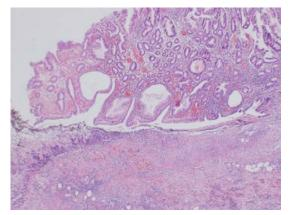

Fig. 1 – Ulceration of the gastric mucosa (hematoxylin and eosin, ×4).

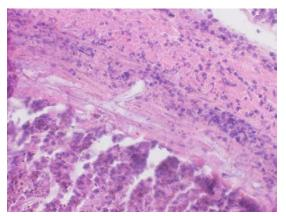

Fig. 3 – Angioinvasion by *hyphae* (hematoxylin and eosin, ×40).

Discussion

Mucormycosis is the second most frequent fungal infection in immunocompromised patients, but recently it has also been detected in immunocompetent hosts ⁵. Our patient was on corticosteroid and immunomodulatory therapy (prednisone and methotrexate), which is not unusual for the development of fungal infection. However, to the best of our knowledge, she is the first patient who had developed gastrointestinal mucormycosis on the background of rheumatoid arthritis. Symptoms of gastrointestinal mucormycosis could be unspecific and vague, and they include nonspecific abdominal pain, intraabdominal abscess, distention associated with nausea and vomiting, fever, and hematochezia 11. Our patient had severe diarrhea with watery and bloody stools, which led clinicians to suspect colitis and perform a colonoscopy. Nausea, vomiting, or other stomach-related symptoms were absent, so gastroscopy was not carried out. The endoscopic appearance of colonic mucosa had been consistent with Crohn's disease, although histopathological diagnosis did not confirm Crohn's colitis. There are few reported cases of this rare infection misdiagnosed as inflammatory bowel diseases (IBD) ^{12, 13}. Further differential diagnosis includes tumor, appendicitis, and typhlitis ^{14–17}. Gastric mucormycosis is often represented as ulceration with or without perforation and is much less common as a plaque-like lesion or exophytic ulcerated mass ^{18–20}.

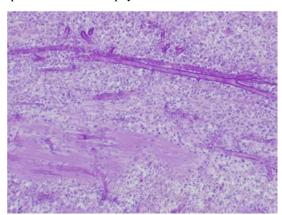

Fig. 2 – Broad non-septate *hyphae* with branching (periodic acid-Schiff, ×20).

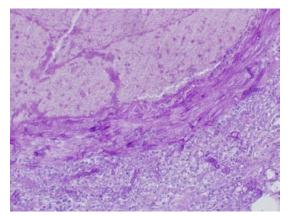

Fig. 4 – Angioinvasion by *hyphae* (periodic acid-Schiff, \times 20).

Therefore, with unspecific symptoms and unusual presentation, diagnosis is very difficult to achieve, and it requires a high rate of clinical suspicion and early multiple biopsies or surgical resection of the infected organ. Histopathological analysis of biopsied material is based on hematoxylin and eosin-stained tissue sections showing characteristic broad aseptate *hyphae*, which frequently have irregular and 90 degrees branching ⁵. In our case, histpathological examination of the colonic biopsy specimens showed signs of acute inflammation. Mucormycosis was detected only in the surgical specimen of the resected stomach. An autopsy was not performed, so we did not establish disseminated mucormycosis.

Disseminated mucormycosis is documented in only 3% of cases ²¹. Usually, hematogenous spreading occurs from the lungs and is less common from the alimentary tract, sinuses, and cutaneous lesions. Clinical presentation is unspecific and includes a wide range of symptoms (cerebral infection, kidney failure, hepatosplenomegaly, paralytic ileus).

The mortality rate is very high, over 90%, and diagnosis is often made on autopsy ²².

In the case of gastrointestinal mucormycosis, serial targeted biopsies from the rectum, colon, terminal ileum, and stomach are necessary. However, diagnosis is often delayed. There are no specific serologic markers, and microbiological tests are unreliable, with positive cultures in only 50% of cases ¹⁵. Polymerase chain reaction (PCR) methods are still in the research phase, and their benefit is only in confirmation of histopathological diagnosis ⁵.

Despite aggressive medical treatment, the mortality of gastrointestinal mucormycosis is very high, approximately 85%, due to delayed diagnosis ²¹.

Only 25% of cases of gastrointestinal mucormycosis are diagnosed antemortem ²¹, so a high level of clinical suspicion and prompt diagnosis is crucial for reducing mortality.

The best therapeutic approach for mucormycosis (in general and especially for gastrointestinal mucormycosis) is a combination of antifungal therapy and extensive surgery. According to recommendations of the European Society of Clinical Microbiology and Infectious Diseases and the European Confederation of Medical Mycology (ESCMID), the treatment of choice is *iv* administration of liposomal amphotericin B at a dose of at least 5 mg/kg daily ^{23, 24}. Amphotericin is the medicine that has the best penetration through tis-

sue and the least side effects. For patients who are not responding to amphotericin, posaconazole and other broadspectrum azole are advised ⁵. Extensive surgical removal of all necrotic tissue is also required. Frozen sections are often recommended for clear resection margins. And finally, it is necessary to withdraw or reduce immunosuppressive drugs and deferoxamine and to regulate hyperglycemia and acidosis in diabetic patients ⁸.

Additionally, the ESCMID recommends prophylactic administration of fluconazole in any patient with recent abdominal surgery and recurrent gastrointestinal perforations or anastomotic leakages, considering these conditions create a great risk for developing invasive candidiasis, which can be a life-threatening fungal infection as well as mucormycosis ^{25, 26}.

Conclusion

Bearing in mind the high mortality of gastrointestinal mucormycosis, it is very important to obtain high awareness among clinicians of this deadly infection to achieve a prompt diagnosis and effective therapy. Furthermore, considering that diagnosis is dependent on biopsy, it is necessary to develop new noninvasive rapid tests to establish mucormycosis as urgently as possible and to avoid the worst outcome.

REFERENCES

- Kontoyiannis DP, Lionakis MS, Lewis RE, Chamilos G, Healy M, Perego C, et al. Zygomycosis in a tertiary care cancer center in the era of aspergillus active antifungal therapy: a case control observational study of 27 recent cases. J Infect Dis 2005; 191(8): 1350–60.
- Marr KA, Carter RA, Crippa F, Wald A, Corey L. Epidemiology and outcome of mould infections in hematopoietic stem cell transplant recipients. Clin Infect Dis 2002; 34(7): 909–17.
- Gleissner B, Schilling A, Anagnostapolous I, Siehl I, Thiel E. Improved outcome of zygomycosis in patients with hematological diseases? Leuk Lymphoma 2004; 45(7): 1351–60.
- Gomes MZR, Levis RE, Kontoyiannis DP. Mucormycosis caused by unusual mucormycetes, non-Rhizopus, -Mucor, and -Lichtheimia species. Clin Microbiol Rev 2011; 24(2): 411–45.
- Kontoyiannis DP, Lewis RE. Invasive zygomycosis: update on pathogenesis, clinical manifestations, and management. Infect Dis Clin North Am 2006; 20(3): 581–607, vi.
- Martinello M, Nelson A, Bignold L, Shaw D. "We are what we eat!" Invasive intestinal mucormycosis: A case report and review of the literature. Med Mycol Case Rep 2012; 1(1): 52–5.
- 7. Spellberg B, Edwards J Jr, Ibrahim A. Novel perspectives on mucormycosis: pathophysiology, presentation, and management. Clin Microbiol Rev 2005; 18(3): 556–69.
- Agha FP, Lee HH, Boland CR, Bradley SF. Mucormycoma of the colon: early diagnosis and successful management. Am J Roentgenol 1985; 145(4): 739–41.
- 9. *Ibrahim AS, Spellberg B, Walsh TJ, Kontoyiannis DP*. Pathogenesis of mucormycosis. Clin Infect Dis 2012; 54(Suppl 1): S16–22.
- Kennedy KJ, Daveson K, Slavin MA, Van Hal SJ, Sorell TC, Lee A. et al. Mucormycosis in Australia: contemporary epidemiology and outcomes. Clin Microbiol Infect 2016; 22(9): 775–81.
- 11. Kulkarni RV, Thakur SS. Invasive gastric mucomycosis-a case report. Indian J Surg 2015; 77(Suppl 1): 87–9.
- 12. Abidi ZM, Coelho-Prabhu N, Hargreaves J, Weiland T, Van Dyken I, Tande A, et al. Mucormycosis in patients with inflammatory

- bowel disease: case series and review of the literature. Case Rep Med 2014; 2014: 637492.
- Shankaralingappa S. Unsuspected invasive gastrointestinal mucormycosis masquerading as inflammatory bowel disease: A pathologist's perspective. Indian J Pathol Microbiol 2019; 62(2): 332–4.
- Echo A, Horsepian RV, Shen GK. Localized cecal zygomycosis following renal transplantation. Transpl Infect Dis 2005; 7(2): 68–70.
- Alghamdi A, Lutynski A, Minden M, Rotstein C. Successful treatment of gastrointestinal mucormycosis in an adult with acute leukemia: case report and literature review. Curr Oncol 2017; 24(1): 61–4.
- Forrester JD, Chandra V, Shelton AA, Weiser TG. Gastrointestinal mucormycosis requiring surgery in adults with hematologic malignant tumors: literature review. Surg Infect (Larchmt) 2015; 16(2): 194–202.
- 17. Debata PK, Panda SK, Dash A, Mohanty R, Mallick BN. An unusual presentation of colonic mucormycosis mimicking carcinoma colon a surgeon's perspective. Int J Surg Case Rep 2015; 10: 248–51.
- Lee SH, Son YG, Sohn SS, Ryn SW. Successful treatment of invasive gastric mucormycosis in a patient with alcoholic liver cirrhosis: A case report. Exp Ther Med 2014; 8(2): 401–4.
- Kgomo MK, Elnagar AA, Mashoshoe K, Thomas P, Van Hougenhouck-Tulleken WG. Gastric mucormycosis: A case report. World J Clinl Infect Dis 2018; 8(1): 1–3.
- Pruthvi BC, Anuradha Rao CK, Rupashree S, Deepak S, Vikram S, Jayaprakash B, et al. Gastric mucormycosis masquerading as malignancy in an immunocompetent host. Arab J Gastroenterol 2010; 11(4): 227–9.
- Roden MM, Zaoutis TE, Buchanan WL, Knudsen TA, Sarkisova TA, Schaufele RL, et al. Epidemiology and outcome of zygomycosis: a review of 929 reported cases. Clin Infect Dis 2005; 41(5): 634–53.

- 22. Verma GR, Lobo DR, Walker R, Bose SM, Gupta KL. Disseminated mucormycosis in healthy adults. J Postgrad Med 1995; 41(2): 40–2.
- 23. Cornely OA, Cuenca-Estrella M, Meis JF, Ullmann AJ. European Society of Clinical Microbiology and Infectious Diseases (ESCMID) Fungal Infection Study Group (EFISG) and European Confederation of Medical Mycology (ECMM) 2013 joint guidelines on diagnosis and management of rare and emerging fungal diseases. Clin Microbiol Infect 2014; 20 Suppl 3: 1–4.
- 24. Skiada A, Pagano L, Groll A, Zimmerli S, Dupont B, Lagron K, et al. Zygomycosis in Europe: analysis of 230 cases accrued by the registry of the European Confederation of Medical Mycology (ECMM) Working Group on Zygomycosis between 2005 and 2007. Clin Microbiol Infect 2011; 17(12): 1859–67.
- 25. Cornely O.A, Bassetti M, Calandra T, Garbino J, Kullberg BJ, Lortholary O, et al. ESCMID* guideline for the diagnosis and management of Candida diseases 2012: non-neutropenic adult patients. Clin Microbiol Infect 2012; 18 Suppl 7: 19–37.
- Einav S, Raveh D, Lachish T, Baumstarck K, Martin C, Martin-Loeches I, et al. Candida prophylaxis and treatment in critically ill patients after abdominal surgery: a survey of practice. Surg Infect (Larchmt) 2019; 20(6): 510–8

Received on July 31, 2020 Revised on February 25, 2021 Accepted on February 26, 2021 Online First March 2021